## Percutaneous Trigeminal Nerve Radiofrequency Rhizotomy Guided by Computerized Tomography with Three-dimensional Image Reconstruction

Jen-Tsung Yang, MD, PhD; Martin Lin, MBChB; Ming-Hsueh Lee, MD; Hsu-Huei Weng<sup>1,2</sup>, MD, MPH, PhD; Han-Hung Liao<sup>1</sup>, RT

- **Background:** Percutaneous radiofrequency trigeminal rhizotomy offers high rates of complete pain relief for classic idiopathic trigeminal neuralgia. When performed under fluoroscopy, it may cause anxiety for an inexperienced neurosurgeon owing to lack of familiarity with the regional anatomy, lack of reliable landmarks on fluoroscopy, and perceived risks associated with inadvertent puncture of neurovascular structures near the foramen ovale. The purpose of this study is to describe a new procedure to maximize patient security and shorten operative time.
- **Methods:** From January 2006 to May 2009, 79 patients with trigeminal neuralgia underwent computerized tomography (CT)-guided percutaneous radiofrequency trigeminal rhizotomy under local anesthesia at Chang Gung Memorial Hospital. These patients included 22 men and 57 women, whose ages ranged from 36 to 88 years. The authors analyzed the use of CT with three-dimensional image reconstruction for the guidance of rhizotomy needle placement to determine possible difficulties during surgery and to predict the outcome of surgery.
- **Results:** The surgical outcome of CT-guided trigeminal rhizotomy was good in 63 (80%, 95% confidence interval [CI] 69.2-88.0%) of the 79 patients with more than 90% (95% CI 87.5-93.7%) pain relief. The outcomes did not differ from those of the fluoroscopy-guided procedures. However, the median time for adequate rhizotomy needle placement in the foramen ovale was reduced in the CT-guided compared with that in fluoroscopy-guided procedure (14 minutes and 40 minutes, respectively; p < 0.001) and the intra-operative discomfort of the patients was also decreased. There were no intra-operative failures.
- **Conclusion:** For percutaneous trigeminal rhizotomy, three-dimensional image reconstruction provides for precise placement of the rhizotomy needle in a safe and timely manner, which improves patient comfort and shortens operative time. *(Chang Gung Med J 2010;33:679-83)*

# Key words: trigeminal neuralgia, radiofrequency trigeminal nerve rhizotomy, computerized tomography, percutaneous

Correspondence to: Dr. Jen-Tsung Yang, Department of Neurosurgery, Chang Gung Memorial Hospital at Chiayi. 6, W. Sec., Jiapu Rd., Puzih City, Chiayi County 613, Taiwan (R.O.C.) Tel.: 886-5-3621000 ext. 2864; Fax: 886-5-3623002; E-mail: jents716@ms32.hinet.net

From the Department of Neurosurgery; <sup>1</sup>Department of Diagnostic Radiology, Chang Gung Memorial Hospital at Chiayi, Chang Gung University College of Medicine, Taoyuan, Taiwan; <sup>2</sup>Department of Respiratory Care, Chang Gung Institute of Technology, Chiayi Campus, Taoyuan, Taiwan.

Received: Nov. 6, 2009; Accepted: May 28, 2010

Trigeminal neuralgia is a common syndrome that manifests as facial pain. Its epidemiology has not been well described in the Asian population; however, it is presumed to share many clinical similarities with that in Caucasian patients with perhaps greater involvement of the mandibular branch than the maxillary branch of the trigeminal nerve.<sup>(1)</sup> After excluding secondary trigeminal neuralgia caused by multiple sclerosis and intracranial mass lesions, the condition is diagnosed by clinical presentation.<sup>(2)</sup>

Various anticonvulsants, either alone or in combination, remain the first choice in the medical treatment of trigeminal neuralgia.<sup>(3)</sup> Microvascular decompression or minimally invasive percutaneous lesioning of the trigeminal nerve, such as radiofrequency rhizotomy, glycerol rhizolysis, and balloon compression, are reserved for patients refractory to medication.<sup>(4,5)</sup> Among the percutaneous techniques, radiofrequency rhizotomy offers the highest rates of complete pain relief.<sup>(6,7)</sup> It is generally advised for elderly patients unfit for surgical microvascular decompression and for patients refractory to conservative treatment.

Percutaneous radiofrequency rhizotomy is a treatment modality not yet popularized owing to the perceived risk associated with fluoroscopy-guided puncture by neurosurgeons. In this study, we advocate the routine use of computerized tomography (CT) with the acquisition of a reconstructed three-dimensional image for the localization of the foramen ovale to refine the fluoroscopy-guided Hartel's procedure.<sup>(8)</sup>

#### METHODS

From January 2006 to May 2009, 79 patients with trigeminal neuralgia underwent CT-guided percutaneous radiofrequency trigeminal rhizotomy as an outpatient procedure at our hospital. A visual analogue scale (VAS), consisting of a 10 cm line with the two endpoints labeled as "no pain" and "most intense pain imaginable", was used to assess pain intensity. All of the patients had medical failure with carbamazepine and baclofen for at least 3 months and rated their pain as 9/10 or 10/10 on the VAS.

A light analgesic, ketorolac (30 mg, IV), was administered to the patient. Following Hartel's procedure, the rhizotomy needle (straight cannula, 10 cm  $\times$  5 mm, 22 gauge, Tyco Healthcare Group LP, Mass, U.S.A.) was inserted 2.5 cm lateral to the oral commissure, advanced in the direction of the medial aspect of the pupil, and then set smoothly around the foramen ovale without patient discomfort. Screening brain CT (Light Speed Plus, GE Medical Systems, WI, U.S.A.) was performed to exclude intracranial lesions. Treatment was aborted if organic lesions in the posterior fossa were found to be the cause of the neuralgia.

The rhizotomy needle was advanced under CT guidance (Fig. 1), and its appropriate position was confirmed by three-dimensional image reconstruction using 1.25-mm-thick slices (Advantage Workstation 4.0, GE Medical Systems, WI, U.S.A.) (Fig. 2). The correct localization and subsequent

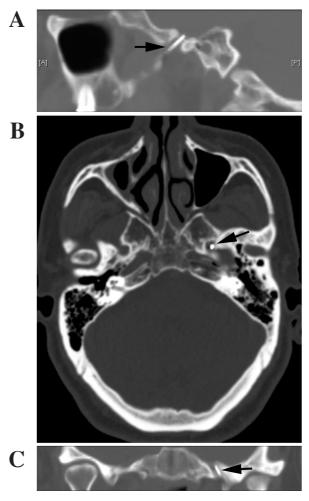

**Fig. 1** Computerized tomography scans show the rhizotomy needle (arrow) well placed within the left foramen ovale in (A) sagittal, (B) axial, and (C) coronal views.

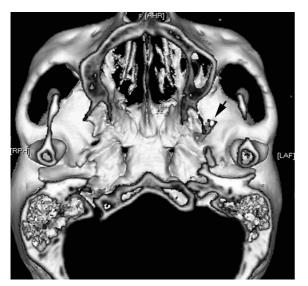

**Fig. 2** Reconstructed three-dimensional image shows the rhizotomy needle (arrow) in the left foramen ovale.

lesioning depended on the reproduction of paresthesia upon stimulation, covering the distribution of a specific division of the trigeminal nerve. The lesion at the Gasserian ganglion was made by radiofrequency thermocoagulation (Radionics, Inc. Burlington, MA, U.S.A.) at 60°C for 60 seconds under propofol sedation without intubation.

A single operating neurosurgeon performed the CT-guided percutaneous trigeminal nerve radiofrequency rhizotomy for all 79 cases. The operative time was compared with that in 69 cases with fluoroscopic guidance from 2002 to 2005 in the same hospital. The different operative times between the two groups were compared with the two-sample Wilcoxon Rank-sum test because of non-normal distribution. All statistical analyses were performed with STATA statistical software (version 11.0, Stata Corp, College Station, TX, U.S.A.). A probability value of less than 0.05 was considered significant.

#### RESULTS

The time for adequate rhizotomy needle placement in the foramen ovale, obtained with the aid of CT with three-dimensional image reconstruction, ranged from 4 to 38 minutes (median: 14, interquartile range [IQR]: 10-18 minutes) which was shorter than that in the fluoroscopy-guided procedure (median: 40, IQR: 25-55 minutes) (*p* < 0.001) (Fig. 3). The patients felt more comfortable because of the shorter operative time and decreased frequency of needle adjustment. All of the punctures of the foramen ovale were successful without technical failure. There was complete follow-up in all patients, ranging from 3 months to 3.6 years (19.33  $\pm$  10.94 months). The results were good with pain relief of more than 90% (95% confidence interval [CI] 87.5-93.7%) (decrease in VAS score from 9-10/10 to 0-1/10) in sixty-three (approximately 80%) (95% CI 69.2-88.0%) of the 79 patients. The other 20% (95% CI 12.0-30.8%) experienced various degrees of pain relief, rated as 2/10 to 10/10 on the VAS. There was no operative mortality and fewer than 32% (95% CI 21.6-43.1%) of the patients had permanent adverse effect of mild facial numbness postoperatively.

#### DISCUSSION

Percutaneous trigeminal rhizotomy for the treatment of trigeminal neuralgia was first attempted by Hartel in 1914, and radiofrequency lesioning was introduced by Sweet in the early 1970s. Although the procedure has been an established treatment for trigeminal neuralgia for decades with successful pain relief in about 78% of patients,<sup>(9)</sup> the importance of accurate placement of the rhizotomy needle cannot be overemphasized. Around the foramen ovale, the foramen lacerum (posteriorly), inferior orbital fissure (superiorly), carotid artery (medially), and jugular

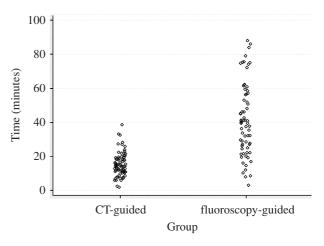

**Fig. 3** The scattered dot graph shows the duration (in minutes) of CT-guided and fluoroscopy-guided rhizotomy needle placement in the foramen ovale. p < 0.001 between groups.

foramen may be punctured accidentally, leading to catastrophic neural and vascular sequelae.<sup>(10)</sup> Even with a clean puncture into the foramen ovale, insertion of the rhizotomy needle farther than planned can result in complications such as carotid-cavernous fistula, cranial nerve pareses, cerebrospinal fluid fistula, and intracranial hemorrhage.<sup>(11)</sup> Since then, various descriptions have been made to improve visualization under fluoroscopy and skin landmarks have been devised to facilitate the localization of the foramen ovale.<sup>(12)</sup> However, these can be confusing for an inexperienced surgeon and at times, the foramen ovale cannot be observed with confidence under a fluoroscope. Intraoperative failure rates have been reported to be as high as 4%.<sup>(13)</sup>

Percutaneous puncture of the foramen ovale has evolved from fluoroscopic guidance to the use of CT, and more recently, the employment of various neuronavigation systems, in an attempt to maximize the outcome and minimize morbidity and mortality from inadvertent puncture of vital structures around the foramen ovale.<sup>(14-16)</sup> The addition of three-dimensional imaging reconstruction has produced effective and safe results.<sup>(13,17,18)</sup> In our procedure, the relationship of the rhizotomy needle within the foramen ovale is better appreciated on three-dimensional images than on the traditionally obtained coronal and sagittal scans. It assists the operating surgeon in building a clear mental picture of where to direct the rhizotomy needle and it confers confidence and hastens the maturation of this commonly feared procedure.

In summary, three-dimensional image reconstruction for treatment of trigeminal neuralgia allows precise placement of the rhizotomy needle in a timely manner, which not only improves the surgeon's skill, but also makes the patient more comfortable by shortening the operative time.

#### REFERENCES

- Loh HS, Ling SY, Shanmuhasuntharam P, Zain R, Yeo JF, Khoo SP. Trigeminal neuralgia. A retrospective survey of a sample of patients in Singapore and Malaysia. Aust Dent J 1998;43:188-91.
- 2. Zakrzewska JM. Diagnosis and differential diagnosis of trigeminal neuralgia. Clin J Pain 2002;18:14-21.
- 3. Eisenberg E, River Y, Shifrin A, Krivoy N. Antiepileptic drugs in the treatment of neuropathic pain. Drugs 2007;67:1265-89.

- 4. Tatli M, Satici O, Kanpolat Y, Sindou M. Various surgical modalities for trigeminal neuralgia: literature study of respective long-term outcomes. Acta Neurochir 2008;150:243-55.
- 5. Toda K. Operative treatment of trigeminal neuralgia: review of current techniques. Oral Surg Oral Med Oral Pathol Oral Radiol Endod 2008;106:788-805.
- 6. Lopez BC, Hamlyn PJ, Zakrzewska JM. Systemic review of ablative neurosurgical techniques for the treatment of trigeminal neuralgia. Neurosurgery 2004;54:973-82.
- Meng FG, Wu CY, Liu YG, Liu L. Virtual reality imaging technique in percutaneous radiofrequency rhizotomy for intractable trigeminal neuralgia. J Clin Neurosci 2009;16:449-51.
- 8. Hartel F. Ueber die intracranielle injektions behandlung der trigeminus neuralgie. Med Klin 1914;10:582-4.
- Broggi G, Franzini A, Lasio G, Giorgi C, Servello D. Long-term results of percutaneous retrogasserian thermorhizotomy for "essential" trigeminal neuralgia: considerations in 1000 patients. Neurosurgery 1990;26:783-7.
- Ray B, Gupta N, Ghose S. Anatomic variations of foramen ovale. Kathmandu Univ Med J 2005;3:64-8.
- Kaplan M, Erol FS, Ozveren MF, Topsakal C, Sam B, Tekdemir I. Review of complications due to foramen ovale puncture. J Clin Neurosci 2007;14:563-8.
- Tatli M, Sindou M. Anatomoradiological landmarks for accuracy of radiofrequency thermorhizotomy in the treatment of trigeminal neuralgia. Neurosurgery 2008;63:129-37.
- Gusmão S, Oliveira M, Tazinaffo U, Honey CR. Percutaneous trigeminal nerve radiofrequency rhizotomy guided by computerized tomography fluoroscopy. J Neurosurgery 2003;99:785-6.
- Bale RJ, Laimer I, Martin A, Schlager A, Mayr C, Rieger M, Czermak BV, Kovacs P, Widmann G. Frameless stereotactic cannulation of the foramen ovale for ablative treatment of trigeminal neuralgia. Neurosurgery 2006;59:394-401.
- Goerss SJ, Atkinson JLD, Kallmes DF. Variable size percutaneous balloon compression of the gasserian ganglion for trigeminal neuralgia. Surg Neurol 2009;71:388-91.
- Woerdeman PA, Willems PW, Noordmans HJ, Tulleken CA, van der Sprenkel JW. Application accuracy in frameless image-guided neurosurgery: a comparison study of three patient-to-image registration methods. J Neurosurg 2007;106:1012-6.
- Liu M, Wu CY, Liu YG, Wang HW, Meng FG. Threedimensional computed tomography-guided radiofrequency trigeminal rhizotomy for treatment of idiopathic trigeminal neuralgia. Chin Med Sci J 2005;20:206-9.
- Sekimoto K, Koizuka S, Saito S, Goto F. Thermogangliolysis of Gasserian ganglion under computed tomography fluoroscopy. J Anesth 2005;19:177-9.

### 3D 電腦斷層影像重組導引經皮三叉神經根射頻切斷術

楊仁宗 林修竹 李明學 翁旭惠1.2 廖漢弘1

- 背景:經由表皮三叉神經根射頻切斷術可提供典型三叉神經痛的高治癒率。然而,對此技術較無經驗的神經外科醫師,常在施行傳統X光透視定位射頻針時,由於對於此處解剖位置的不熟悉,因而擔心傷及鄰近卵圓孔的正常神經血管結構。此研究之目的在於提出新的手術方式以增加病人手術安全性及縮短手術時間。
- 方法:從2006年1月至2009年5月,共79位三叉神經痛病患於局部麻醉下,在嘉義長庚紀念醫院接受3D電腦斷層影像重組導引經由表皮三叉神經根射頻切斷術。這些病患包括22位男性及57位女性,年紀從36至88歲。本文作者分析使用3D電腦斷層重組技術去置放射頻針之可能困難及其手術預後。
- 結果: 3D 電腦斷層影像重組導引三叉神經根射頻切斷術在 79 位病人中有 63 位病人可得到 90% (95% 信賴區間為 87.5-93.7%) 以上的三叉神經痛症狀解除,此和傳統 X 光透視 定位技術之治療結果相似。然而,置放射頻針至卵圓孔的中位手術時間可從 40 分鐘 減少至 14 分鐘,病人在手術中的不舒服亦可減少,且無手術中定位失敗之情形。
- 結 論: 治療三叉神經痛,使用 3D 電腦斷層影像重組導引射頻針之方法,可提供手術的安全性,改善病人手術中的舒適度,及縮短手術時間。
  (長庚醫誌 2010;33:679-83)
- 關鍵詞:三叉神經痛,三叉神經根射頻切斷術,電腦斷層,經皮術

長庚醫療財團法人嘉義長庚紀念醫院 神經外科; b放射診斷科;長庚大學 醫學院; <sup>2</sup>長庚技術學院 呼吸照護系 受文日期:民國98年11月6日;接受刊載:民國99年5月28日 通訊作者:楊仁宗醫師,長庚醫療財團法人嘉義長庚紀念醫院 神經外科。嘉義縣613朴子市嘉朴路西段6號。 Tel.: (05)3621000轉2864; Fax: (05)3623002; E-Mail: jents716@ms32.hinet.net