### Acute Myelomonocytic Leukemia with Abnormal Eosinophils: A Case Report with Multi-Modality Diagnostic Work-up

Sheng-Tsung Chang<sup>1</sup>, MD; Yen-Chuan Hsieh<sup>1</sup>, BS; Li-Ping Lee<sup>1</sup>, BS; Ching-Cherng Tzeng<sup>1</sup>, MD; Shih-Sung Chuang<sup>1,2</sup>, MD

Acute myeloid leukemia (AML) with recurrent genetic abnormalities often carries a favorable prognosis. AML with inv(16)(p13q22) occurs predominantly in younger patients and usually shows granulocytic and monocytic differentiation with abnormal eosinophils. It is referred to as acute myelomonocytic leukemia with abnormal eosinophils (AMML Eo). We report a case in a 27-year-old man with leukocytosis (10.6x10<sup>3</sup>/µL with 34% blasts), thrombocytopenia and splenomegaly. Marrow aspiration showed 47% blasts and 33% eosinophils, of which 19% were morphologically abnormal with both eosinophilic and basophilic cytoplasmic granules. Cytochemically, the blasts were positive for myeloperoxidase while the granules of abnormal eosinophils were positive for naphthol ASD chloroacetate esterase. With flow cytometric immunophenotyping the blasts expressed CD13, CD33, CD117, myeloperoxidase and CD34. Marrow trephine showed 90% cellularity with 40% blasts expressing CD34, CD117, and myeloperoxidase on immunohistochemistry. Chromosomal analysis reveled a karyotype of 46, XY, inv(16)(p13q22). This case illustrates a typical AMML Eo confirmed by a multi-modality diagnostic approach including morphology, cytochemistry, flow cytometry, immunohistochemistry, and conventional cytogenetic study. (*Chang Gung Med J 2006;29:532-7*)

# Key words: acute myeloid leukemia, acute myelomonocytic leukemia, chromosome translocation, eosinophil.

A cute myeloid leukemias (AMLs) with recurrent genetic abnormalities are defined as a distinct group of acute leukemias in the new World Health Organization (WHO) classification. They have a high rate of complete remission and a favorable prognosis.<sup>(1)</sup> The most commonly identified abnormalities are reciprocal translocations: t(8;21), inv(16)/t(16,16), t(15,17) and various translocations involving the 11q23 breakpoint. All of these categories have certain degrees of correlation with morphology. AML with inversion or translocation involving chromosome bands 16p13 and 16q22 accounts for 3% to 5% of all AML cases.<sup>(2,3)</sup> This type of AML shows increased and abnormal eosinophils in 85% of cases and is classified as acute myelomonocytic leukemia with abnormal eosinophils (AMML Eo) in 50% of cases. The remaining cases show granulocytic (non-eosinophilic), myelomonocytic, monocytic, megakaryocytic, or only minimal differentiation.<sup>(4)</sup> Several clinical studies have shown that the patients with AMML Eo achieve higher complete remission rates when treated with high dose cytarabine in the consolidation phase.<sup>(5,6)</sup> Here we report a typical case of AMML Eo in which a multi-modality diagnostic work-up was used to reach the diagnosis.

From the Department of Pathology, 1Chi-Mei Medical Center, Tainan; 2Taipei Medical University, Taipei.

Received: Sep. 27, 2005; Accepted: Dec. 15, 2005

Correspondence to: Dr. Shih-Sung Chuang, MD, Department of Pathology, Chi-Mei Foundational Medical Center. 901, Chung-Hwa Rd, Yung-Kang City, Tainan, Taiwan 710, R.O.C. Tel.: 886-6-2812811 ext. 53686; Fax: 886-6-2511235; E-mail: cmh5301@mail.chimei.org.tw

#### **CASE REPORT**

In February 2005, a 27-year-old Canadian Caucasian man visited the emergency department due to painful swelling of the right leg for one day and body weight loss of 11.3 kg. He was admitted under the impression of cellulitis. However, laboratory tests showed mild anemia (hemoglobin 13.9 g/dL), mild leukocytosis (WBC 10.6 x  $10^3/\mu$ L) with 34% blasts and 0% eosinophils, marked thrombocytopenia (76 x  $10^3/\mu$ L), and elevated C-reactive protein (33.4 mg/L) and lactate dehydrogenase (738 IU/L) levels. Abdominal sonography revealed splenomegaly up to 13.5 cm while chest radiography was unremarkable.

He received a bone marrow aspiration and biopsy. Wright-Giemsa and cytochemical stains including myeloperoxidase (MPO),  $\alpha$ -Naphthyl butyrate esterase (BE), naphthol ASD chloroacetate esterase (CLE) and combined esterase stain (BE/CLE) were performed on the marrow aspirate. Flow cytometric immunophenotyping was performed using marrow aspirate, which was centrifuged in Biocoll separation solution (Biochrom KG, Berlin, Germany) and the mononuclear cell layer was then re-suspended at 1x107 cell/mL before incubation with antibodies at room temperature. The suspension was centrifuged, washed with phosphate buffered saline, and incubated with fluorochrome (phycoerythrin [PE], fluorescein isothiocyanate [FITC] or peridinin-chlorophyll [PerCP]) conjugated monoclonal antibodies and analyzed with a FACSCalibur flow cytometer (Becton Dickinson [BD], San Jose, CA) and CellQuest software. The antibody panels included CD14/CD45 (PE/PerCP), CD3/HLA-DR, CD19/ $\kappa$ , CD19/ $\lambda$ , CD19/CD10, CD20/CD5, CD13/CD34, p-glycoprotein/CD33, CD117/CD33, CD7/CD33, CD13/CD56, CD11b/CD33, and CD11c/CD15 (PE/FITC). To detect cytoplasmic antigens, the cellular suspension was pretreated with FACS permeabilizing solution 2 (BD) before incubation with the conjugated antibodies including CD33/cytoplasmic MPO (cMPO) and cCD22/cytoplasmic terminal deoxynucleotidyl transferase (cTdT) (PE/FITC) (all from BD except for TdT, from Serotec, Oxford, UK). Immunohistochemical stains on the biopsy specimen were performed using anti-CD34 (Serotec Inc., Raleigh, NC, USA), CD117 and MPO (Dako Cytomation, Glostrup, Denmark) with pressure-cooking antigen retrieval in citrate pH 6.0 and appropriate positive controls. Cytogenetic study was done on marrow mononuclear cells harvested directly and after a 24hour culture. Metaphases were banded by a conventional trypsin-Giemsa banding technique and the karyotype was interpreted according to the International System for Human Cytogenetic Nomenclature (ISCN, 1995).<sup>(7)</sup>

The marrow aspirate smears showed 47% blasts without Auer rods, 5% monocytes, and 33% eosinophils and their precursors including morphologically normal (14%) and abnormal (19%) populations. In addition to the normal-appearing eosinophilic granules, the abnormal eosinophilic precursors contained large, basophilic granules (Fig. 1A). Cytochemically, the blasts stained positive for MPO while the large, basophilic granules in the abnormal eosinophils stained positive for CLE (Fig. 1B-D). Flow cytometric immunophenotyping showed that these blasts expressed myeloid antigens CD13, CD33, CD117, and MPO in addition to HLA-DR and CD34 (Fig. 2). A fraction (30%) of these blasts expressed CD11c. They were negative for CD3, CD5, CD7, CD10, CD11b, CD14, CD15, CD19, CD20, cCD22, CD56, p-glycophorin, and TdT. The marrow trephine was hypercellular with 90% cellularity and 40% of the cellular components were small to medium-sized blasts. Immunohistochemically, these blasts expressed CD34, CD117 and MPO (Fig. 3). Chromosomal analysis of 22 metaphases revealed that 18 cells exhibited pericentric inversion of chromosome 16, i.e. inv(16) (p13q22) (Fig. 4); while four cells showed a normal karvotype.

After a complete diagnostic work-up, AMML Eo with inv(16)(p13q22) was diagnosed and this patient returned to Canada for treatment.

#### DISCUSSION

The overall incidence of acute leukemia is approximately 4/100,000 population per year, with 70% of these cases being AML. AML is a heterogeneous clonal disorder with individual cases exhibiting variations in clinical presentation, cellular morphology, therapeutic response and overall prognosis. In a cytogenetic study of 235 cases of AML in Taiwanese, Tien et al. identified 12 cases with

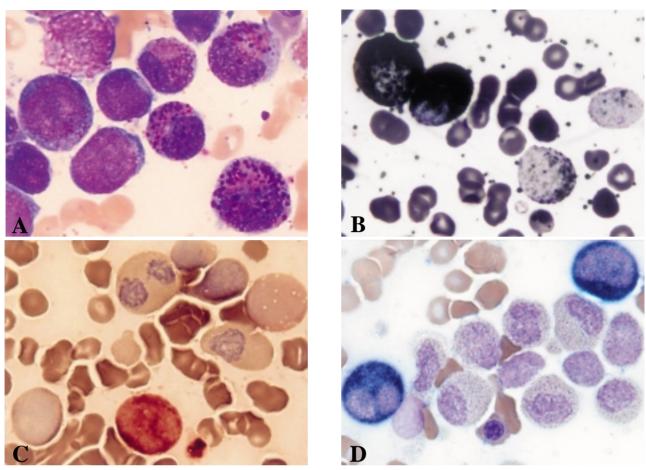

**Fig. 1** (A) Marrow aspirate smear shows blasts and abnormal eosinophilic precursors containing a mixture of normal eosionphilic granules and large, basophilic granules (Wright-Giemsa stain). (B) The blasts are positive for myeloperoxidase. (C) The marrow monocytic component is highlighted by a naphthyl butyrate esterase stain. (D) In addition to myoperoxidase-positivity as shown in Figure 1B, the abnormal granules in the eosinophilic precursors are positive for naphthol ASD chloroacetate esterase. (1000x)

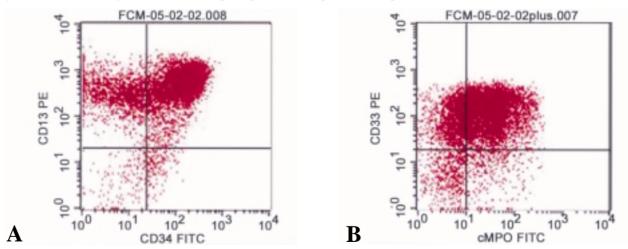

Fig. 2 (A) The blasts express myeloid antigens CD13/CD34 and (B) cytoplasmic CD33/myeloperoxidase (Flow cytometric immunophenotyping).

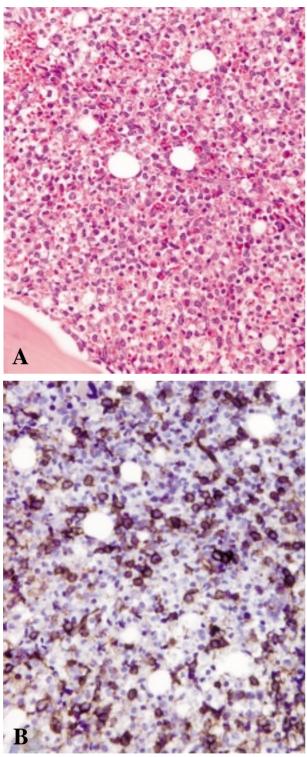

**Fig. 3** (A) Bone marrow biopsy shows packed marrow with blasts and eosinophils. (H & E stain, 400x). (B) These blasts express CD34 ( immunohistochemical stain, 400x).



**Fig. 4** Chromosomal analysis shows inv(16)(p13q22) with pericentric inversion of chromosome 16 (arrow).

inv(16) and 11 of these were AMML Eo, accounting for 24% (11/45 cases) of AML-M4.<sup>(8)</sup> They found that the patents with inv(16) had the longest median complete remission rate and median survival time, followed by those with t(15;17) and t(8;21). A more recent cytogenetic study of 111 cases of Taiwanese childhood acute leukemia revealed four AML-M4 cases among 30 cases of AML. Of the three AML-M4 cases with cytogenetic abnormalities, one was AMML Eo with t(7;16)(q21;q22).<sup>(9)</sup> Follow-up information on this patient was not available.

The most important diagnostic clue in our case was the high percentage of marrow eosinophils, more than half of which were morphologically abnormal. Peripheral blood eosinophilia is occasionally encountered as a reactive process secondary to infection/inflammation (allergy, parasitic infection, or drug reaction) and non-myeloid neoplasms such as acute lymphoblastic leukemia, and peripheral Tcell and Hodgkin lymphomas. Clonal eosinophilic proliferations are neoplastic disorders involving clonal expansion of eosinophils in AMML Eo, myelodysplastic syndrome (MDS), and chronic myeloproliferative disorders (CMPD) including chronic myelogenous leukemia, chronic eosinophilic leukemia, and idiopathic hypereosinophilic syndrome. The marrow blast count of 47% in our case excluded the possibility of idiopathic hypereosinophilic syndrome, MDS, and CMPD. Although excess blasts may be seen in the blastic phase of chronic myelogenous leukemia, there was no Philadelphia chromosome on conventional cytogenetic study in our case, thus excluding this possibility.

The altered expression of gene products from genetic aberrations in AML may contribute to the initiation or progression of leukemogenesis. The inv(16)(p13q22) or t(16;16)(p13;q22) result in the fusion of the *CBF*  $\beta$  (core binding factor  $\beta$  subunit) gene at 16q22 to the MYH11 gene at 16p13, which encodes the smooth muscle myosin heavy chain. The resultant chimeric protein blocks hematopoietic differentiation that characterizes AML.<sup>(10)</sup> Recent clinical and experimental studies strongly support the concept that the *CBF*  $\beta$  fusion genes are present in potential leukemic precursor cells but that additional mutations, such as those involving mutations involving RTKs and RAS genes, are necessary for transformation.<sup>(11)</sup> By conventional cytogenetics, inv(16) is a subtle rearrangement that may be overlooked when metaphase preparations are suboptimal. Under these circumstances, the use of interphase fluorescent in situ hybridization and reverse transcription-polymerase chain reaction may be necessary to document the genetic alternations.<sup>(1,3)</sup>

This case illustrates a typical case of AMML Eo. The presumptive diagnosis was raised because of the immature and mature eosinophils with abnormal cytoplasmic granules (particularly evident at the promyelocytic and myelocytic stages of differentiation) and was confirmed by a multi-modality diagnostic approach including morphology, cytochemistry, immunohistochemistry, flow cytometry, immunohistochemistry, and conventional cytogenetics.

#### REFERENCES

 Brunning RD, Matutes E, Flandrin, Vardiman J, Bennett J, Hrad D, Harris NL. Acute myeloid leukaemia with recurrent cytogenetic abnormalities. In: Jaffe ES, Harris NL, Stein H, Vardiman JW, eds. World Health Organization classification of tumors. Pathology and genetics of tumors of hematopoietic and lymphoid tissues. Lyon: IARC Press, 2001:81-7.

- Perkins D, Brennan S, Carstairs K, Bailey D, Pantalony D, Poon A, Fernandes B, Dube I. Regional cancer cytogenetics: a report on 1,143 diagnostic cases. Cancer Genet Cytogenet 1997;96:64-80.
- Tanaka K, Arif M, Eguchi M, Shintani T, Kumaravel TS, Asaoku H, Kyo T, Dohy H, Kamada N. Interphase fluorescence in situ hybridization overcomes pitfalls of Gbanding analysis with special reference to underestimation of chromosomal aberration rates. Cancer Genet Cytogenet 1999;115:32-8.
- Farhi DC, Chai CC, Edelman AS, Parveen T, Vo TLT. Acute myeloid leukemia. In: Pathology of bone marrow and blood cells. Philadelphia: Lippincott Williams & Wilkins Co., 2004:201-27.
- Larson RA, Williams SF, Le Beau MM, Bitter MA, Vardiman JW, Rowley JD. Acute myelomonocytic leukemia with abnormal eosinophils and inv(16) or t(16;16) has a favorable prognosis. Blood 1986;68:1242-9.
- 6. Grimwade D, Walker H, Oliver F, Wheatley K, Harrison C, Harrison G, Rees J, Hann I, Stevens R, Burnett A, Goldstone A. The importance of diagnostic cytogenetics on outcome in AML: analysis of 1612 patients entered into the MRC AML 10 trial. The Medical Research Council Adult and Children's Leukaemia Working Parties. Blood 1998;92:2322-33.
- Mitelman F, ed. ISCN (1995): An International System for Human Cytogenetic Nomenclature. Basel: S. Karger, 1995.
- 8. Tien HF, Wang CH, Lin MT, Lee FY, Liu MC, Chuang SM, Chen YC, Shen MC, Lin KH, Lin DT. Correlation of cytogenetic results with immunophenotype, genotype, clinical features, and ras mutation in acute myeloid leukemia. A study of 235 Chinese patients in Taiwan. Cancer Genet Cytogenet 1995;84:60-8.
- 9. Yang CP, Wu JH, Hung IJ, Jaing TH. Cytogenetic pattern of childhood leukemia in Taiwan. J Formos Med Assoc 2000;99:281-9.
- Kundu M, Chen A, Anderson S, Kirby M, Xu L, Castilla LH, Bodine D, Liu PP. Role of Cbfb in hematopoiesis and perturbations resulting from expression of the leukemogenic fusion gene Cbfb-MYH11. Blood 2002;100: 2449-56.
- Reilly JT. Pathogenesis of acute myeloid leukemia and inv(16)(p13;q22): a paradigm for understanding leukaemogenesis? Br J Haematol 2005;128:18-34.

## 急性骨髓性白血病合併異常嗜伊紅性白血球: 以多種檢驗方法診斷的一例病例報告

### 張聖宗 謝炎娟 李麗萍 曾慶誠 莊世松1.2

具有常見之基因異常的急性骨髓性白血病 (AML) 通常有較高的完全緩解率以及較佳的預後。在 16 號染色體有 inv(16)(p13q22) 之基因轉位的急性骨髓性白血病通常好發於年輕的病人,其骨髓中常可以見到不正常的嗜酸性白血球,分類上被歸在 AMML Eo 或者稱為 M4 Eo。我們報告一例 27 歲之病患,其表現為在週邊血液中有白血球增多 (10.6×10<sup>3</sup>/µL, 包含 34% 芽細胞) 以及血小板減少 (76×10<sup>3</sup>/µL) 之情形。腹部超音波顯示併有脾臟腫大達 13.5 公分。骨髓穿刺檢驗發現高達 47% 的芽細胞以及增多的嗜酸性白血球 (佔 33%),其中有 19% 為不正常嗜酸性白血球,其細胞質中同時含有嗜酸以及嗜鹼性顆粒。細胞化學染色包含骨髓過氧化酶 (MPO) 以及 naphthol ASD chloroacetate esterase 分別在芽細胞以及不正常嗜酸性白血球 中被表現出來。以流式細胞儀來分析芽細胞的免疫型,發現它們具有朝向顆粒球分化之免疫型。骨髓切片檢查發現過多的細胞,其中有 40% 的芽細胞,免疫組織化學染色顯示他們同時表現 CD34, CD117 和 MPO。染色體分析發現在 16 號染色體上有 inv(16)(p13q22) 之基因轉位。這是一個少見的 AMML Eo 病例,我們採用多種檢驗方法,包含型態學、流式細胞儀以及染色體分析加上細胞化學、免疫組織化學染色來確定診斷。(長庚醫誌 2006;29:532-7)

關鍵字:急性骨髓性白血病,急性骨髓單核球性白血病,染色體易位,嗜酸性白血球。

1奇美醫院 病理部,2台北醫學大學 病理學科 受文日期:民國94年9月27日;接受刊載:民國94年12月15日 索取抽印本處:莊世松醫師,奇美醫院 病理部。台南縣710永康市中華路901號。Tel.: (06)2812811 ext. 53686; Fax: (06)2511235; E-mail: cmh5301@mail.chimei.org.tw